SPOT DIAGNOSIS

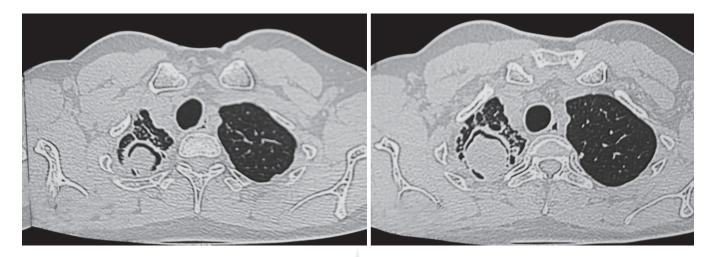

This is the HRCT thorax of a 45-year-old man who was presented with hemoptysis. There is no fever and no dyspnea. What is the diagnosis and what is this radiological sign?

Dr Rudrajit Paul

